# Caso Clínico / Clinical Case

# STREPTOCOCCUS GALLOLYTICUS BACTERAEMIA ASSOCIATED WITH COLONIC ADENOMATOUS POLYPS

A. MURINELLO<sup>1</sup>, P. MENDONÇA<sup>1</sup>, C. HO<sup>1</sup>, P. TAVARES<sup>1</sup>, H. PERES<sup>1</sup>, R. RIO TINTO<sup>2</sup>, A. MORBEY<sup>1</sup>, C. CAMPOS<sup>1</sup>, A. LÁZARO<sup>1</sup>, A. MILHEIRO, M. J. ARIAS, J. OLIVEIRA<sup>1</sup>, S. BRAZ<sup>1</sup>

#### Resumo

A bacteriémia por *Streptococcus gallolyticus* associa-se frequentemente ao carcinoma colorrectal, tornando obrigatória a colonoscopia nestas situações. A endocardite bacteriana e a artrite séptica são também comuns neste tipo de bacteriémias. Tem sido levantada a hipótese das bactérias intestinais poderem ter um papel promotor de hiperproliferação celular aberrante em lesões cólicas pré-neoplásicas, aparentemente devido a processos inflamatórios crónicos e produção de metabolitos carcinogénicos. Os autores apresentam o caso dum doente com vários pólipos adenomatosos tubulares do cólon direito, em dois dos quais se demonstrou uma área de displasia de alto grau adjacente a zona de colite infecciosa bacteriana, associados a quadro clínico de infecção sistémica por *Streptococcus gallolyticus* e artrite do tornozelo.

#### INTRODUCTION

The aetiology of colon cancer can be related to environmental and hereditary factors (1). Bacteria have been linked to cancer by two mechanisms: chronic inflammation and production of carcinogenic metabolites (2). Intestinal microflora has been reported to have an action on the pathogenesis of colon cancer (3). For some authors it appears to act as a promoter of aberrant hyperproliferative behaviour in preneoplastic lesions (4). It would be of interest to substantiate any relationship between Streptococcus gallolyticcus (formerly known as Streptococcus bovis 1) (5) colonic carriage, colonic polyps and particularly the type of polyp and its malignant potential. Burns (6) demonstrated that highly premalignant polyps were found to be more often associated with Streptococcus gallolyticcus carriage than were benign polyps. The frequency of involvement of Streptococcus gallolyticcus bacteraemia in colorectal neoplasia is, however, the subject of controversy, due to its association with both benign (diverticulosis, inflammatory bowel disease, cecal volvulus, perirectal abscess,

#### Summary

Bacteraemia due to *Streptococcus gallolyticus* is frequently associated with colorectal carcinoma, making evaluation of the gastrointestinal tract by colonoscopy obligatory in such cases. Bacterial endocarditis and purulent arthritis are also common in patients with these bacteraemias. Intestinal bacteria could behave as promoters of aberrant hyperproliferative behaviour in preneoplastic colorectal lesions, apparently due to chronic inflammatory processes and production of carcinogenic metabolites. The authors treated a patient with several tubular adenomatous polyps of the right colon, two of which showed areas of high-grade dysplasia adjacent to areas of infectious bacterial colitis associated with *Streptococcus gallolyticus bacteraemia* and unilateral ankle arthritis.

GE - J Port Gastrenterol 2006, 13: 152-156

hemorrhoids, benign polyps) and malignant disease of the colon (6,7,8).

Enterococci are the predominant Streptococci isolated from human feces, but Streptococcus gallolyticcus has also been found in the faecal flora of 10 to 16% of healthy human subjects (6,9). In an interesting study by Leport (10) of 77 infections with group D Streptoco-ccus endocarditis, colonic polyps were significantly more frequent in the *Streptococcus gallolyticus* group (67%) than in the Enterococcus group (21%). In this study, the frequency of colonic carcinoma was also significantly higher in patients found to have Streptococcus gallolyticcus endocarditis (18%) than in patients with Enterococcus endocarditis (2%). Isolation of Streptococcus gallolyticcus in blood cultures is diagnostically significant, because this bacteria is a normal inhabitant of the gastrointestinal tract, and bacteraemia and endocarditis due to these bacteria are often associated with colorectal neoplasia (11,12,13,14). A full evaluation of the gastrointestinal tract in patients with Streptococcus gallolyticcus bacteraemia, with or without endocarditis, is mandatory, due to high frequency of isolation of

Recebido para publicação: 26/09/2005 Aceite para publicação: 15/02/2006

Departments of Internal Medicine 1, Pathology, Histopathology, Surgery and Gastroenterology, Curry Cabral Hospital, Lisbon, Portugal.
Department of Gastroenterology, St<sup>o</sup> Ant<sup>o</sup> Capuchos Hospital, Lisbon. Portugal.

*Streptococcus gallolyticcus* in the blood of patients with various gastrointestinal diseases (6,7,8). Pyogenic arthritis as a complication of colonic neoplasia was also referred to by some authors (15,16,17).

Recently it was reported that patients with colorectal cancer have increased faecal carriage of Streptococcus gallolyticcus (56%) compared to normal individuals and patients with benign diseases of the colon, such as colonic diverticulosis, inflammatory bowel disease, cecal volvulus, perirectal abscess and hemorrhoids (10-23%) (6,7,8). The lower percentages of faecal carriage of Streptococcus gallolyticcus found by Burns (6) were attributed by the author to the different methodology of the study, but even so, a statistical significant, progressively higher percentage of faecal carriage of Streptococcus gallolyticcus was demonstrated between normal individuals and patients with tubular adenomas, tubulovillous adenomas, villous adenomas and patients with colorectal cancer. These results raise the question of whether it is the malignant milieu of the colon that promotes the growth of Streptococcus gallolyticcus or if Streptococcus gallolyticcus contributes in some way to the malignant milieu. (6).

In addition to colorectal cancer, there have been a few reports of Streptococcus gallolyticcus bacteraemia associated with colonic adenoma (6, 18). The authors treated a patient with several tubular adenomatous polyps of the right colon, two with areas of superficial high-grade dysplasia, one of which was ulcerated. However, surgical sampling did not reveal high-grade dysplasia, rather it showed only several tubular adenomas with low-grade dysplasia, together with adjacent apparent features of infectious colitis on the ulcerated polyp. No malignant tissue was detected, and the patient is well and shows no signs of malignant evolution one year after right hemicolectomy, although we recently found four other adenomatous polyps that probably went undetected in the previous colonoscopy. Two of these were tubulovillous adenomas with low-grade dysplasia and two were tubular adenomas, one with high-grade dysplasia occupying 5% of the glandular area.

## CLINICAL REPORT

A 55 year old Caucasian man was admitted to our Unit in October 2004 complaining of a fever (37.8-38.5° C) almost every evening, of three weeks duration, along with nocturnal diaphoresis and intermittent arthralgia of the right ankle. He denied any other symptoms. He reported frequent consumption of cottage cheese and that he had been to Tunisia the month before. He appeared well nourished and somewhat pale. Temperature was 38.2°C, blood pressure 130/70 mm Hg, heart rate 100 beats p/min. Thoracic and abdominal examinations were normal. There were no signs of anaemia. Painful swelling of the right ankle was apparent, although without other signs of inflammation and infection. Digital rectal touch was normal.

LAB tests revealed: slight normocytic, normochromic anaemia (Hgb 10.8 g/dL), no leucocytosis, normal platelets, ESR 79 mm/1<sup>st</sup> hour, normal coagulation tests; normal SMA-12 biochemical profile; normal serum immunoglobulins; negative ANA, DNA and Coombs tests; slightly elevated C3, C4 and haptoglobin levels. Serology for HAV, HBV, HCV, HIV, CMV, EBV, Herpes virus, Yersinia, Brucella, Borrelia and C. burnetti were all negative; CEA and CA 19.9 levels were normal. Meanwhile, x-ray of the ankle and CT scans of the thorax and abdomen were normal. No endocarditic vegetations were detected on echocardiogram. A complete colonoscopy revealed several sessile and pediculated polyps on the right colon of varying sizes, one morulated polyp at 70 cm (8 mm), one sessile polyp at 80 cm (1,5 cm) and two contiguous sessile polyps at 100 cm (3 cm) (Figure 1). Biopsies of the polyps showed features of tubular adenomas with low-grade dysplasia on the polyp at 70 cm and high-grade dysplasia on the polyps at 80 and 100 cm. After this examination we decided to begin empirical antibiotic therapy with gentamicin and ceftriaxone. The patient became apyretic after the second day of therapy and the arthritis was promptly resolved. Seven days after the colonoscopy, five blood cultures taken the day of admission were all positive for Streptococcus gallolyticcus, sensitive to penicillin G, ampicillin, cefotaxime, erythromycin and clindamycin. Nevertheless, we decided to continue the previously instituted empiric therapy for a complete course of 15 days, due to the good response to therapy. Two consulting gastroenterologists decided on definitive surgical

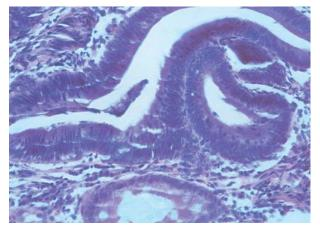

Figura 1 - HEx10: Colon biopsy: tubular adenoma with high-grade dysplasia.

treatment. This decision was based on the size and histopathology of the biggest polyp and its unresectability, the friability of the right hemicolon, and also because it was associated with bacteraemia in five blood cultures, due to the risk of recurrent bacteraemia and possible complications, such as endocarditis. A right hemicolectomy was performed, the surgical specimen revealing a greater number of polyps than were seen on the colonoscopy - both sessile and pediculated polyps at various distances from the distal border: at 5 cm (sessile polyp 4x2x1.5 cm), 6.5 cm (depression area with effacement of the mucosal folds 3x2x0.9 cm) (area of previous biopsy?), 11 cm (two pediculated polyps: 2x1 cm and 2.6x0.5 cm); 14.5 cm (sessile polyp 0.5x0.3 cm), 16 cm (sessile polyp 4.5x3x1 cm), 21.5 cm (sessile polyp 0.3 cm) and 29 cm (sessile polyp 0.9x0.5 cm). On microscopic view the polyps were all tubular adenomas with low-grade dysplasia (Figure 2). No areas of high-grade dysplasia were found in the surgical sample. The biggest of the polyps was ulcerated and had intense transmural neutrophil inflammatory infiltrate (Figure 3) with phlegmonous areas, abscesses and tissue necrosis. The epithelium of the polyps showed areas of accentuated crypt reduction and foci with crypt abscesses (Figura 4), due to infectious colitis, and ischemic colitis. Acute periintestinal lymphadenitis with sinus hystiocytosis was cons-picuous, but no neoplastic tissue was identified. These histopathological features suggested a continuing local infectious process despite the apparen-tly good response to antibiotic the-rapy. No history of prior colon disease was elicited and nor was there any family history of colonic polyposis or colorectal cancer. One year after surgery the patient was doing well, but a follow up colonoscopy done at that time showed four other pediculated polyps, which in retrospect we believe, based on their size, had probably been missed on the previous colonoscopy due to less than optimal bowel cleansing.

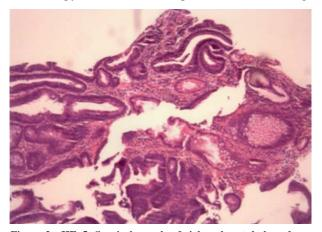

Figura 2 - HEx5: Surgical sample of right colon: tubular adenomas with low-grade dysplasia.

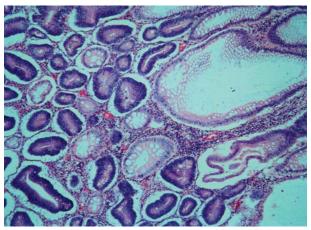

Figura 3 - HEx10: Surgical sample of right colon: tubular adenoma with associated inflammatory infiltrate.

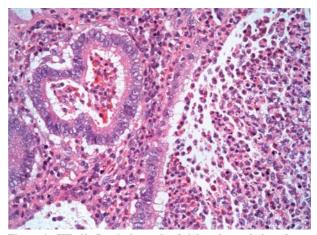

Figura 4 - HEx40: Surgical sample of right colon: tubular adenoma with intense granulocytic inflammatory infiltrate and with crypt abscess.

These were located at 30 cm (10 mm) on the sigmoid colon, at 60 cm (1x0.5 cm), at 62 cm (0.8x0.5 cm) and at 65 cm (2mm) on the transverse colon. All the polyps were removed by colonoscopic polypectomy. The first polyp was a tubular adenoma with low-grade dysplasia, the second and the fourth polyps were tubulovillous adenomas with low-grade dysplasia, but the third polyp was a tubular adenoma with focal high-grade dysplasia occupying 5% of the glandular area. The basal areas of all the polyps did not reveal dysplasia and neoplasic tissue.

A follow up colonoscopy will be done in one year's time and, if normal, again within two to three years. If it continues to be normal, future monitoring will be done with colonoscopies every 3 to 5 years.

### DISCUSSION

Due to the common association between *Streptococcus* gallolyticcus bacteraemia and colorectal cancer and

tubulovillous and villous adenomas, even in patients without previous bowel symptoms, it is recommended that these patients undergo full colonoscopy to screen for colorectal cancer (12,16,17). Changes in local conditions and disruption of capillary channels at the site of co-lorectal neoplasias allow *Streptococcus gallolyticcus* to proliferate and gain entry into the blood stream.

Cells that line the mucosal surface of the bowel form a major mechanical barrier that separates the host's internal milieu from the external environment and function as an integral component of the mucosal immune system. There is intercellular functioning and an amplifying communication network through delivered signals induced by cytokines produced by a number of different cells at the level of bowel mucosa. These cytokines deliver signals that influence the activation, growth, differentiation, or migration of the target cells upon which they act. Individual cells can produce multiple cytokines. Microbial entry is important in the activation of this cytokine signalling network (19).

Since the cytokines expressed in response to bacterial invasion or to other pro-inflammatory agonists have a well documented role in chemotaxis and activation of inflammatory cells, colon epithelial cells appear to be programmed to provide a set of signals for activation of the mucosal inflammatory response in the earliest phases after microbial invasion. Some cytokines and chemokynes activate a spectrum of pro-inflammatory effects (IL-1, IL-8, TNF-α, GM-CSF, monocyte chemotactic protein-1), whereas others downregulate inflammatory responses (IL-10, TGF B1). Invasion of the intestinal mucosa by pathogenic bacteria leads to a marked acute mucosal inflammatory response, induced by the cytokine system network, which is characterized histologically by infiltration with neutrophils and macrophages/monocytes (19).

The adherence of *Streptococcus gallolyticcus* to intestinal epithelial cells seems to be the initial process in colonization and subsequent infection of the host. The adhesion of several opportunistic bacteria to host tissue, mediated through binding to various human cell surfaces or extracellular matrix components (fibronectin, collagen and laminin) is correlated with pathogenicity and, in the case of *Streptococcus gallolyticcus*, the relationship between bacteraemia/endocarditis and carcinoma of the colon suggests the existence of *Streptococcus* gallolyticcus adhesins which allow colonization of both colonic and vascular tissues (4).

Bacterial adherence to various human cells induces synthesis of pro-inflammatory cytokines and chemokynes, and promotes the upregulation of adhesion molecules by engaging bacterial surface adhesins of the moduline class (20). The ability of *Streptococcus gallolyticcus* to adhere to human tumour cells has not been demonstrated. However, the close relationship between *Streptococcus gallolyticcus* bacteraemia and endocarditis and carcinoma suggests the existence of such a mechanism involving the reaction of bacterial adhesins with tumour cell surface receptors (21). In addition, cytokines also appear to promote and enhance bacterial adherence to various cells (22). Recent data show that TNF- $\alpha$  provides a microenvironment conductive to the proliferation of anaerobic bacteria, including *Streptococcus gallolyticcus*, and that IL-8 secretion by colon epithelial cells from different sites is enhanced in various inflammatory diseases. Thus, the ability of *Streptococcus gallolyticcus* to adhere to and stimulate human cells may contribute to the pathogenicity of the bacteria (22).

It was reported that the local action of cytokines or of chemical mediators able to promote vasodilatation and enhancement of capillary permeability may support bacterial entry at the tumour site and increase bacterial adherence to various cells (23). Some authors refer to the potential involvement of Streptococcus gallolyticcus in intestinal carcinogenesis. Ellmerich (4), in a very interesting experimental study in rats, demonstrated that Streptococcus gallolyticcus or its antigens promoted progression of pre-neoplastic lesions through increased formation of hyperproliferative aberrant colonic crypts, enhanced expression of proliferative markers and increased production of IL-8 in the colonic mucosa. Bacterial cell wall proteins were found to be more potent inducers of neoplastic transformation than the intact bacteria. On the other hand, these abnormalities were only demonstrated when pre-neoplastic lesions were already present and not in normal mucosa (4).

Production of inflammatory cytokines, such as TNF-α, IL-1β and IL-6, and the chemokine IL-8, contribute to the normal host defence mechanisms (24), leading to the formation of nitric oxide and free radicals, such as super-oxide, peroxynitrites and hydroxyl radicals, as well as alkylperoxy radicals (25). Owing to their potent mutagenicity, all these molecular species can contribute to neoplastic processes by modifying cellular DNA. In addition, the production of angiogenic factors, such as IL-8 triggered by *Streptococcus gallolyticcus* antigens, in the colonic mucosa may also favour the progression of colon carcinogenesis (26,27).

Contrary to the more commonly reported association between *Streptococcus gallolyticcus* bacteraemia and colorectal cancer, a link to pre-neoplastic adenomatous polyps was rarely reported (4,6,18). Although we cannot assume a cause and effect relationship in the case of our patient, the clinical report includes several commonly assumed criteria that support the hypothesised relationship between colorectal *Streptococcus gallolyticcus*  infection and the progressive development of malignant disease in pre-neoplastic adenomatous polyps. Pyogenic arthritis in a patient with colonic neoplasia is also described by several authors (14,15,16). In our case the arthritis was probably related to *Streptococcus galloly-ticcus* bacteraemia but without the development of pyogenic arthritis, and it behaved as a reactive-type arthritis.

Correspondência:

António Guilherme Neves Murinello Av<sup>a</sup> Eng<sup>o</sup> Ant<sup>o</sup> Azevedo Coutinho, Lt 8 r/c - dto 2750-644 Cascais

2750-044 Cascais

*e-mail:* amurinello@iol.pt or pedroso@netcabo.pt

#### REFERENCES

- Armstrong B, Doll R. Environmental factors and cancer incidence and mortality in different countries with special reference to dietary practice. Int J Cancer 1975; 15: 617-31.
- 2. Parsonnet J. Bacterial infection as a cause of cancer. Environ Health Perspect 1995; 103: 263-8.
- Hill MJ, Drasar BS, Hawksworth G, Aries V, Crowther JS, Williams RE. Bacteria and etiology of cancer of large bowel. Lancet 1970; i: 95-100.
- Ellmerich S, Scholler M, Duranton B, Gossé F, Galluser M, Klein JP, et al. Promotion of intestinal carcinogenesis by *Streptococcus bovis*. Carcinogenesis 2000; 21: 753-6.
- Schlegel L, Grimont F, Grimont PA, Bouvet A. New group D streptococcal species. Indian J Med Res 2004; 119: 252-6.
- Burns CA, McCaughey R, Lauter CB. The association of *Streptococcus bovis* carriage and colon neoplasia: possible relationship with polyps and their premalignant potential. Am J Gastrenterol 1985; 80: 42-6.
- Reynolds JG, Silva E, McCormack WH. Association of *Streptococcus bovis* bacteraemia with bowel disease. J Clin Microbiol 1983; 17: 696-7.
- Klein RS, Catalano MT, Edberg SC, Casey JI, Steigbigel NH. *Streptococcus bovis* septicaemia and carcinoma of the colon. Ann Int Med 1979; 91: 560-2.
- Klein RS, Recco RA, Catalano MT, Edberg SC, Casey JL, Steigbrigel NH. Association of *Streptococcus bovis* with carcinoma of the colon. New Engl J Med 1977; 297: 800-2.
- Leport C, Bure A, Leport J, Vilde JL. Incidence of colonic lesions in Streptococcus bovis and Enterococcus endocarditis. The Lancet 1987; 1:748

- Beebe JL, Koneman EW. Recovery of uncommon bacteria from blood: association with neoplasic disease. Clin Microbiol Rev 1995; 8: 336-56.
- Hossenbux K, Dale BA, Walls AD, Lawrence JR. *Streptococcus bovis* endocarditis and colonic carcinoma: a neglected association. Brit Med J 1983; 287: 21.
- Douglas GW, Levin RH, Sokoloff L. Infectious arthritis complicating neoplasic disease. New Engl J Med 1964; 270: 298-302.
- Moellering RC, Watson KB, Kuntz LJ. Endocarditis due to group D *Streptococci*: comparison of disease caused by *Streptococcus bovis* with that produced by Enterococci. Am J Med 1974; 57: 239-50.
- Lyon LJ, Nevine MA. Carcinoma of the colon presenting as pyogenic arthritis. JAMA 1979; 241: 2060.
- Murinello A, Loureiro M<sup>a</sup>, Joana A, Van-Dunen F, Mota L, Lamarão P, et al. Carcinoma of the colon associated with purulent arthritis. Rev Gastrent Cirurg (Portuguese) 1996; XIII: 23-9.
- Syngal S, Bandipalliam P, Boland R. Surveillance of patients at high risk for colorectal cancer. Med Clin North Amer 2005; 89: 61-84.
- Beeching NJ, Christmas TI, Ellis-Pegler RB, Nicholson GI. Streptococcus bovis bacteremia requires rigorous exclusion of colonic neoplasia and endocarditis. Quart J Med 1985; 56: 439-40.
- Jung HC, Eckmann L, Yan S-K, Panja A, Fierer J, Mozycka-Wroblenska E, et al. A distinct array of proinflammatory cytokines is expressed in human colon epithelial cells in response to bacterial invasion. J Clin Invest 1995; 95: 55-65.
- Hirota K, Osawa R, Nemoto K, Ono T, Micycke Y. Highly expressed human syalic Lewis x antigen on cell surface of *Streptococcus gallolyticcus*. The Lancet 1996; 347: 760.
- Ellmerich S, Djouder N, Scholler M, Klein JP. Production of cytokines by monocytes, epithelial and endothelial cells activated by *Streptococcus bovis*. Cytokine 2000; 12: 26-31.
- Cheung AL, Koomey JM, Lee S, Jaffe EA, Fischetti VA. Recombinant human tumor necrosis factor alpha promotes adherence of *Staphylococcus aureus* to cultured human epitheliod cells. Infect Immunolog 1991; 59: 3827-31.
- 23. Wancke CA, Bistrian B. Recombinant human tumour necrosis factor and recombinant murine interleukin-1 alter the binding of Escherichia coli to intestine, mucin glycoprotein, and the HT29-C1 intestinal cell line. Nutrition 1997; 13: 959-64.
- Janeway CA, Travers P. Immunobiology: The Immune System in Health and Disease. Garland Publishing Inc. New York and London. 1997.
- Oshima H, Bartsch H. Chronic infections and inflammatory processes as cancer risk factors: possible role of nitric oxide in carcinogenesis. Mutat Res 1994; 305: 253-64.
- Norrby K. Interleukin-8 and "de novo" mammalian angiogenesis. Cell Prolif 1996; 29: 315-23.
- Eisma RJ, Spiro JD, Kreutzer DL. Role of angiogenic factors: coexpression of interleukin-8 and vascular endothelial growth factor in patients with head and neck squamous carcinoma. Laryngoscope 1999; 109: 687-93.